## CLINICAL PICTURES OF YAWS AMONG FILIPINOS

Belen Lardizabal – Dofitas, MD FPDS

## REMINDERS

- These photographs are part of a personal collection of Belen L Dofitas, MD
- These photos may not be copied, reproduced, or shared
- These are to be used only for purposes of the Yaws survey among government physicians and dermatologists
- Thank you for your cooperation<sup>©</sup>

Yaws:
Early
stage/
Primary
Yaws





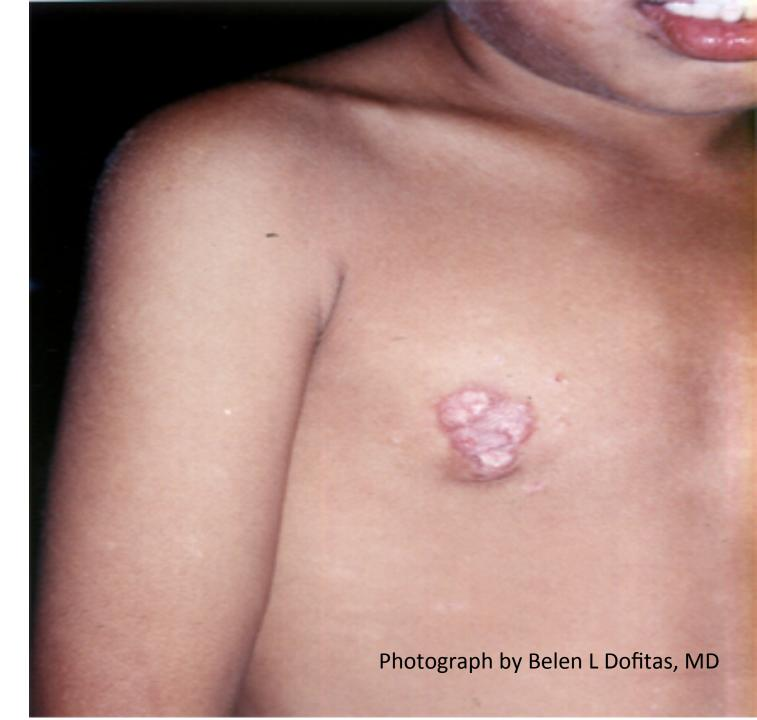

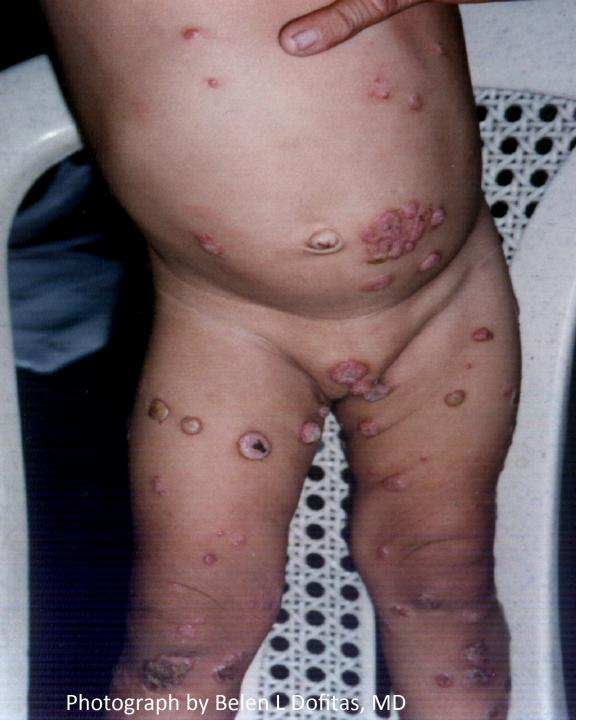

## Secondary yaws

Moist, cauliflowerlike nodules, plaques, and papules